

All	Databases	PubMed	Nucleotide	Protein	Genome	Structure	OMIM	PMC	Journals	Books
Search	PubMed	· for				Go	Clear	Advanced	d Search	
Limits	Preview/Ir	ndex History	Clipboard	Details						
Display	AbstractPlus	i	- Show 2	20 - Sort	By Se	nd to				
All: 1	Free Full Te	ext: 0 Review	v: 0							

**1:** <u>J Card Surg.</u> 2009 Jul-Aug; 24(4): 369-73.

FULL TEXT ONLINE Links

Etiology and management of chylothorax following pediatric heart surgery.

<u>Milonakis M, Chatzis AC, Giannopoulos NM, Contrafouris C, Bobos D, Kirvassilis GV, Sarris GE</u>.

Department of Pediatric and Congenital Cardiac Surgery, Onassis Cardiac Surgery Center, Athens, Greece. milonakis@ath.forthnet.gr

BACKGROUND: Chylothorax after congenital heart surgery (CHD) is a potentially challenging complication. The purpose of this study was to review our experience with the management of chylothorax following congenital heart surgery. METHODS: Between September 1997 and August 2006, of 1341 pediatric patients undergoing correction of congenital heart disease in our institution, 18 (1.3%) developed chylothorax postoperatively. Surgical procedures included tetralogy of Fallot repair in 10 patients, ventricular septal defect closure (one), atrial septal defect with pulmonary stenosis repair (one), Fontan procedure (three), coarctation of the aorta repair (one), aortopulmonary shunt (one), and ligation of patent ductus arteriosus in one patient. All patients followed a therapeutic protocol including complete drainage of chyle collection and controlled nutrition. Somatostatin was used adjunctively in six (33.3%) patients. Surgical intervention was reserved for persistent lymph leak despite maximal therapy. Following resolution of chylothorax, a medium-chain triglyceride diet was implemented for six weeks. RESULTS: There were no deaths. Fifteen patients (83.3%) responded to conservative therapy Lymph leak ranged from 2.5 to 14.7 mL/kg per day for 8 to 42 days. Three patients with persistent drainage required thoracotomy with pleurodesis to achieve resolution, in two of which previously attempted chemical pleurodesis with doxycycline proved ineffective. Duration of lymph leak in this subgroup ranged from 15 to 47 days with 5.1 to 7.4 mL/kg per day output. CONCLUSIONS: Postoperative chylothorax is an infrequent complication of surgery for congenital heart disease and can occur even after median sternotomy in the absence of pathologically elevated venous pressure or Fontan circulation. Although hospitalization can be prolonged, conservative therapy is effective in most cases, while surgical pleurodesis proved successful in the refractory cases.

PMID: 19583606 [PubMed - indexed for MEDLINE]



## Related articles

Postoperative chylothorax after cardiothoracic surgery in children. [Ann Thorac Surg. 2005]

Postoperative chylothorax: differences between patients who received median sternotomy or [J Card Surg. 2006]

Thoracic duct ligation for persistent chylothorax after pediatric cardiothoracic surgery [Ann Thorac Surg. 2009]

Review Use of intravenous immunoglobulins as an adjunct in the conservative mar [Paediatr Anaesth. 1999]

Review Successful management of postoperative chylothorax with fibrin glue in a prema[Can J Surg. 1994]

» See reviews... | » See all...

## **Patient Drug Information**

Doxycycline (Doryx®, Monodox®, Vibramycin® Calcium Syrup, ...) Doxycycline is used to treat bacterial infections, including pneumonia and other respiratory

Source: AHFS Consumer Medication Information

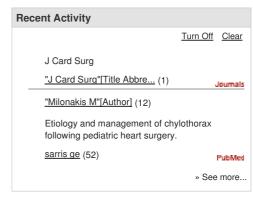

Display AbstractPlus · Show 20 · Sort By · Send to ·